Cardiac skeleton
Anulus fibrosus

Cardiac skeleton

The four valves of the heart are anchored in dense fibrous connective tissue between them, they form a unit, the cardiac skeleton to which the atria and ventricles are attached.



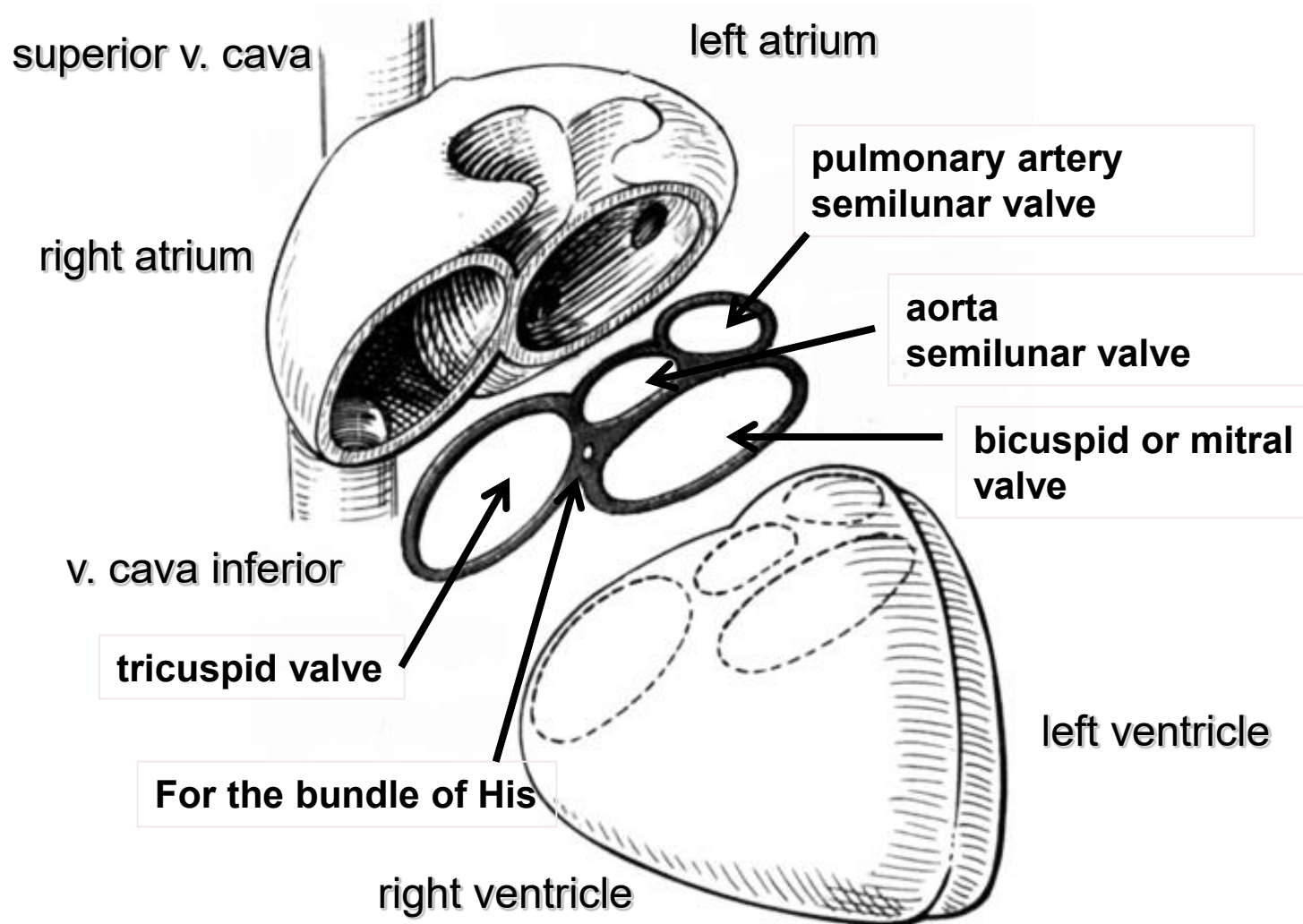

Anulus fibrosus

